



Section of Cardiology

University of Missouri-Columbia College of Veterinary Medicine
 Alan W. Spier, DVM, PhD, DACVIM (Cardiology)
 H. Edward Durham Jr. CVT, LATG

Patient Info

Patient: Hansen, Marie

Patient ID: 367126

Birthdate: 01/26/2005

Address: Maine Coon

Weight: 3.8 kg

Height:

BSA: 0.24 m²

BP:

Referring Dr.:

Interpreting Dr.:

Sonographer: HED

Physical Exam and Diagnosis

2D/M-MODE

LA Diam	1.45 cm	IVSd	0.50 cm
IVSd	0.46 cm	LVIDd	1.19 cm
LVPWd	0.53 cm	LVPWd	0.56 cm
		IVSs	0.67 cm
		LVIDs	0.67 cm
		LVPWs	0.76 cm
		%FS	44.0 %
		Ao Diam	0.77 cm
		LA Diam	1.12 cm
		LA/Ao	1.46



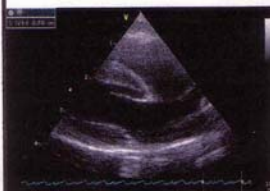

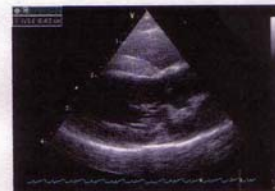

DOPPLER

AV	MV	TV	PV
			PV maxPG 2.96 mmHg

Findings, Recommendations and Instructions

DATE OF EXAM: November 7, 2005

HISTORY: Normal at home. Echo screening for breeding purposes.

EXAM QUALITY: Image quality is adequate.

ECHO FINDINGS: Normal chamber sizes and wall dimensions. Normal systolic function

DOPPLER FINDINGS: No abnormal flow detected by Doppler

SONOGRAPHER'S IMPRESSION: Normal cardiovascular exam.

Signature:

H. Edward Durham Jr. 11-7-05